

Dr Charles Daniels
Specialist Orthodontist

Orthodontic treatment cases **North Sydney Orthodontics**

Age : Adult **Problem** reverse overjet due to mandibular excess.

Treatment : Upper and lower fixed appliances to align the teeth and This severe adult case of crossbite due to excessive size of the lower jaw, required fixed appliances and jaw surgery for correction and took 18 months.



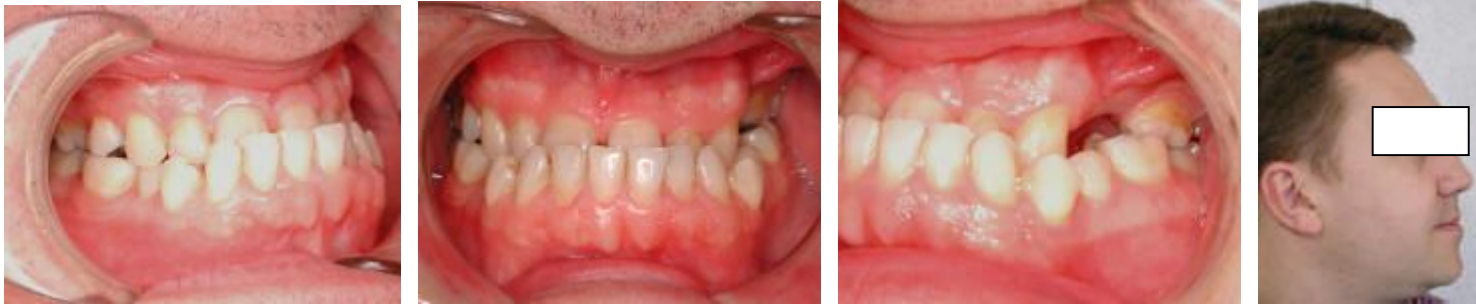

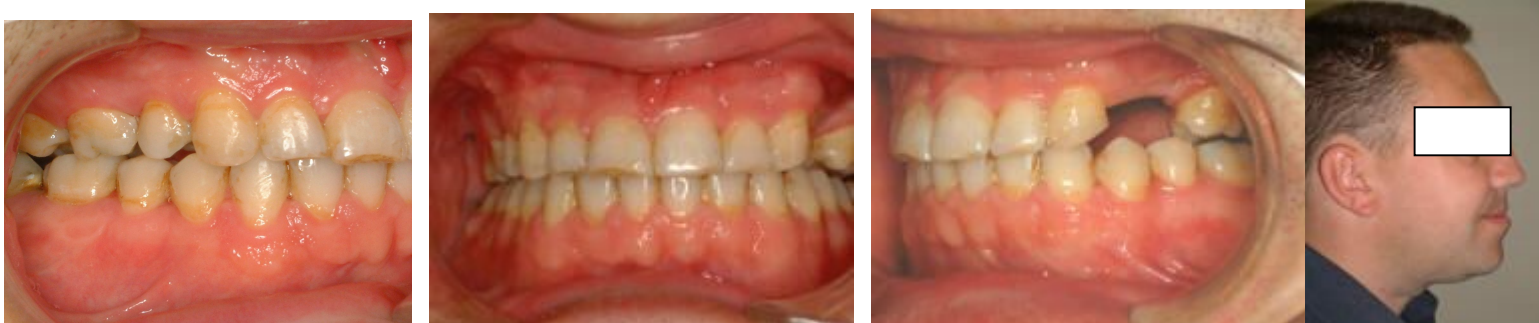

The commercial use of this material is strictly prohibited. Educational use is by permission only © North Sydney Orthodontics 2008