



Dr Charles Daniels
BDS MScD PhD, FDSRCS (Eng)
MOrthRCS(Edin) FDSOrthRCS(Eng)
Specialist Orthodontist

Orthodontic treatment cases TFw

Age Late adolescent **Problems** reverse overjet. **Treatment** Surgical correction of crossbite due to maxillary deficiency (a small upper jaw) required upper and lower fixed appliances and took 24 months. Note the unexpected recession on the upper left canine. This is an uncommon and unpredictable side effect of orthodontic treatment.



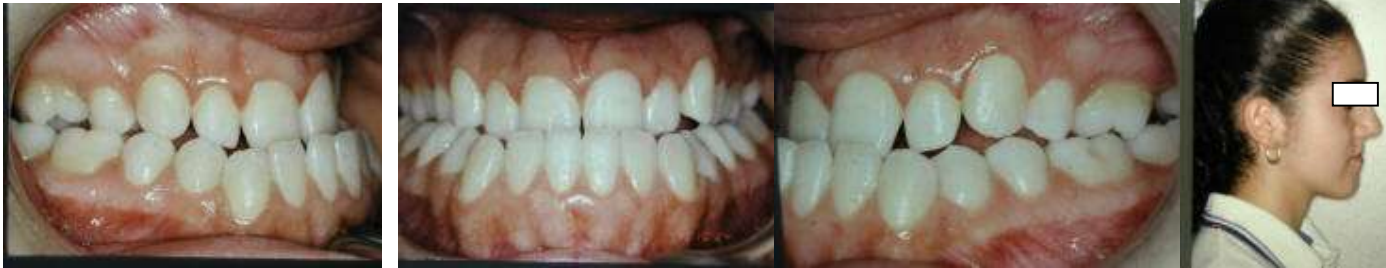

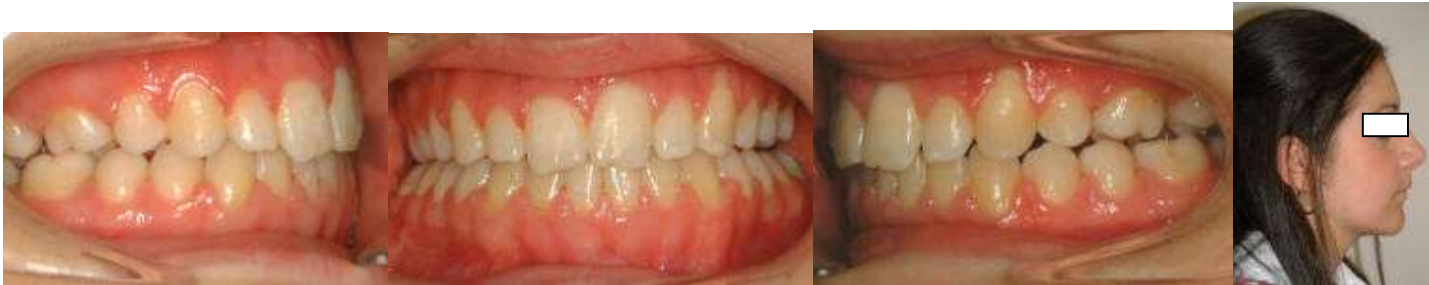

The commercial use of this material is strictly prohibited. Educational use is by permission only © North Sydney Orthodontics 2008