

Dr Charles Daniels
Specialist Orthodontist

Orthodontic treatment cases North Sydney Orthodontics

Age Adolescent **Problem** Dental irregularity, crowding and crossbite. **Treatment** Fixed appliances to upper and lower teeth without dental extraction of first premolars 21 months.



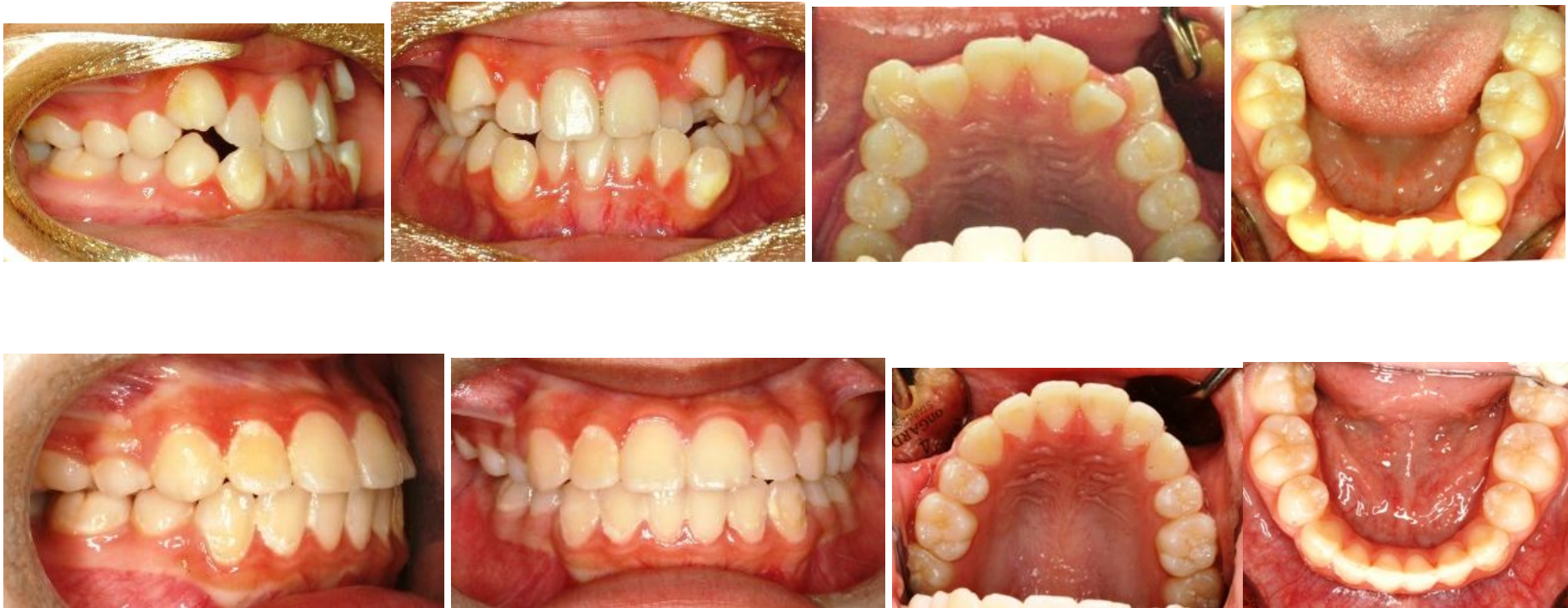

clha

The commercial use of this material is strictly prohibited. Educational use is by permission only © North Sydney Orthodontics 2008