



Dr Charles Daniels
BDS MScD PhD, FDSRCS (Eng)
MOrthRCS(Edin) FDSOrthRCS(Eng)
Specialist Orthodontist

Orthodontic treatment cases CPa

Age Adolescent Problem : Prominent upper incisors, spacing, excessively gummy smile. **Treatment :** Non-extraction, fixed appliances to both arches to carefully close the upper space, correct the incisor angulation and intrude the incisors (to reduce the gumminess).
Treatment time 20 months. Fixed retainers were placed



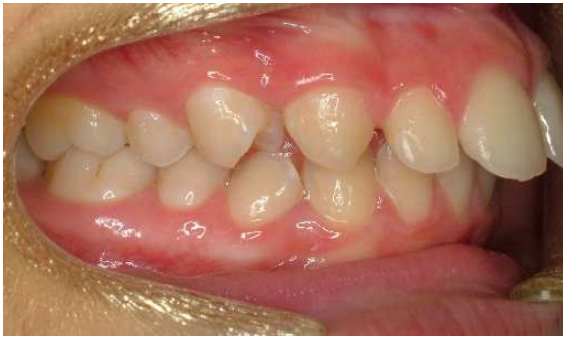

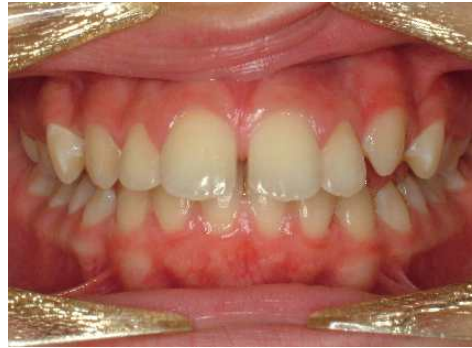

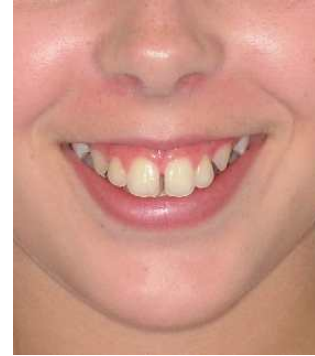

Start



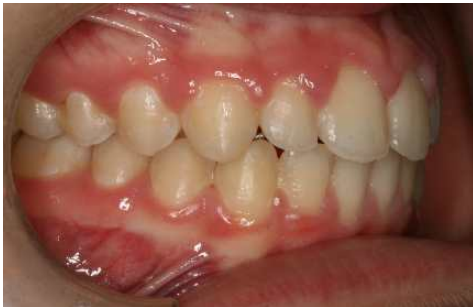

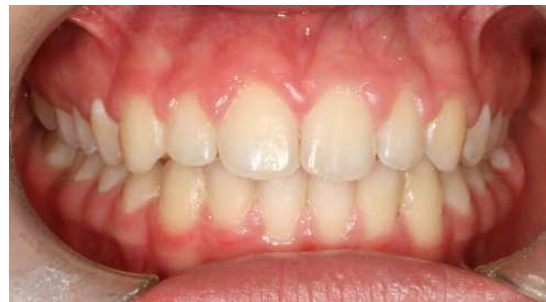

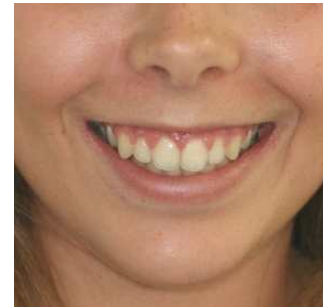

End