

Dr Charles Daniels
Specialist Orthodontist

Orthodontic treatment cases **North Sydney Orthodontics**

Age Adult. **Problem** Crowding. openbite Centreline discrepancy, Poor quality upper first molars. **Treatment** : Extraction of teeth 16, 26 Fixed appliances to both arches to obtain alignment completed in 18 months.



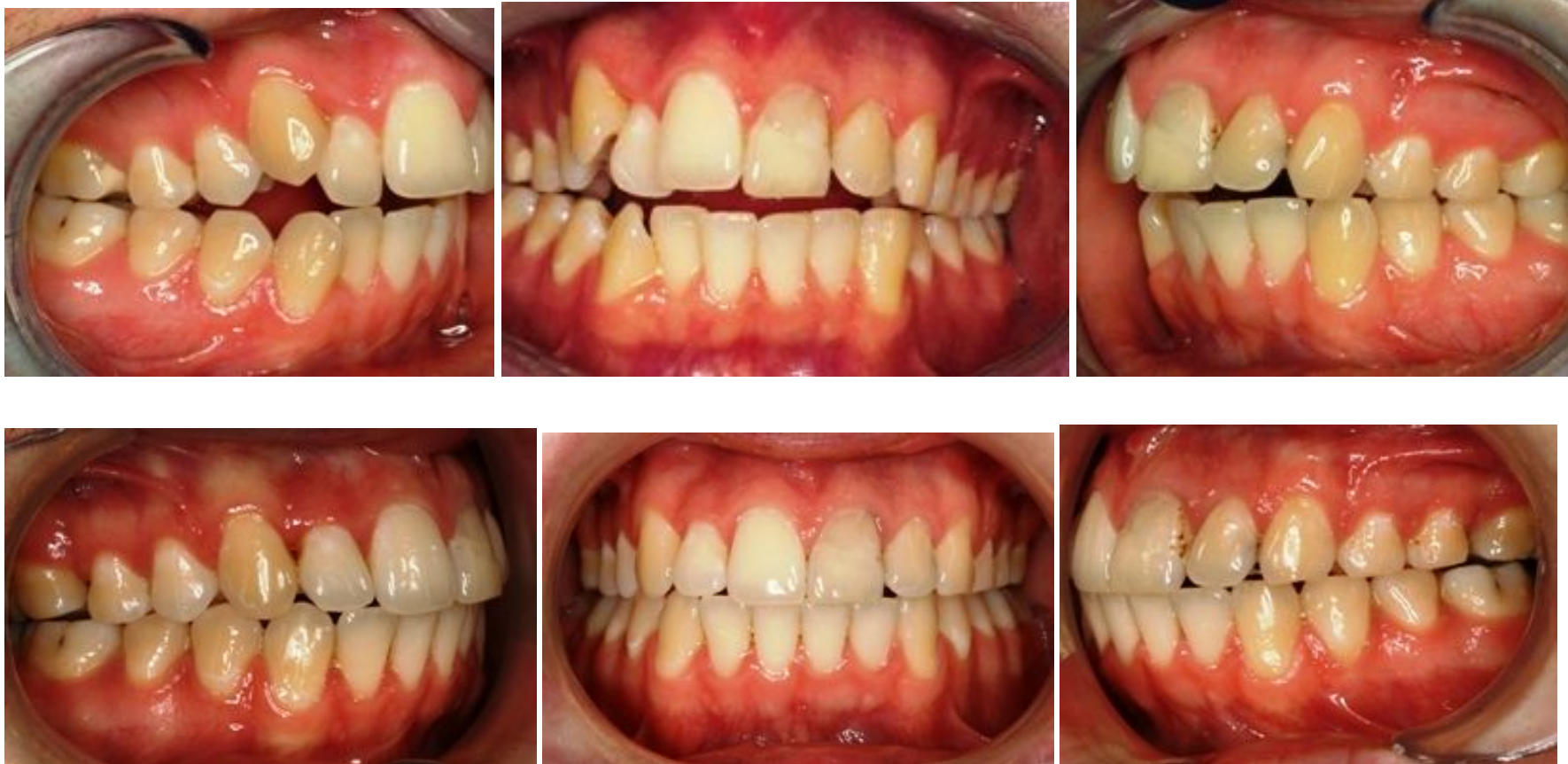

The commercial use of this material is strictly prohibited. Educational use is by permission only © North Sydney Orthodontics 2008