

**Dr Charles Daniels**  
**Specialist Orthodontist**

**Orthodontic treatment cases** **North Sydney Orthodontics**

**Age** : adult **Problems** : severe facial asymmetry, open bite, crowding, crossbite (maxillary deficient). **Treatment** : Upper arch expansion, arch coordination with fixed appliances 2 jaw surgical correction. Extended orthodontics was required after surgery to stabilise the result. Treatment took 30 months.



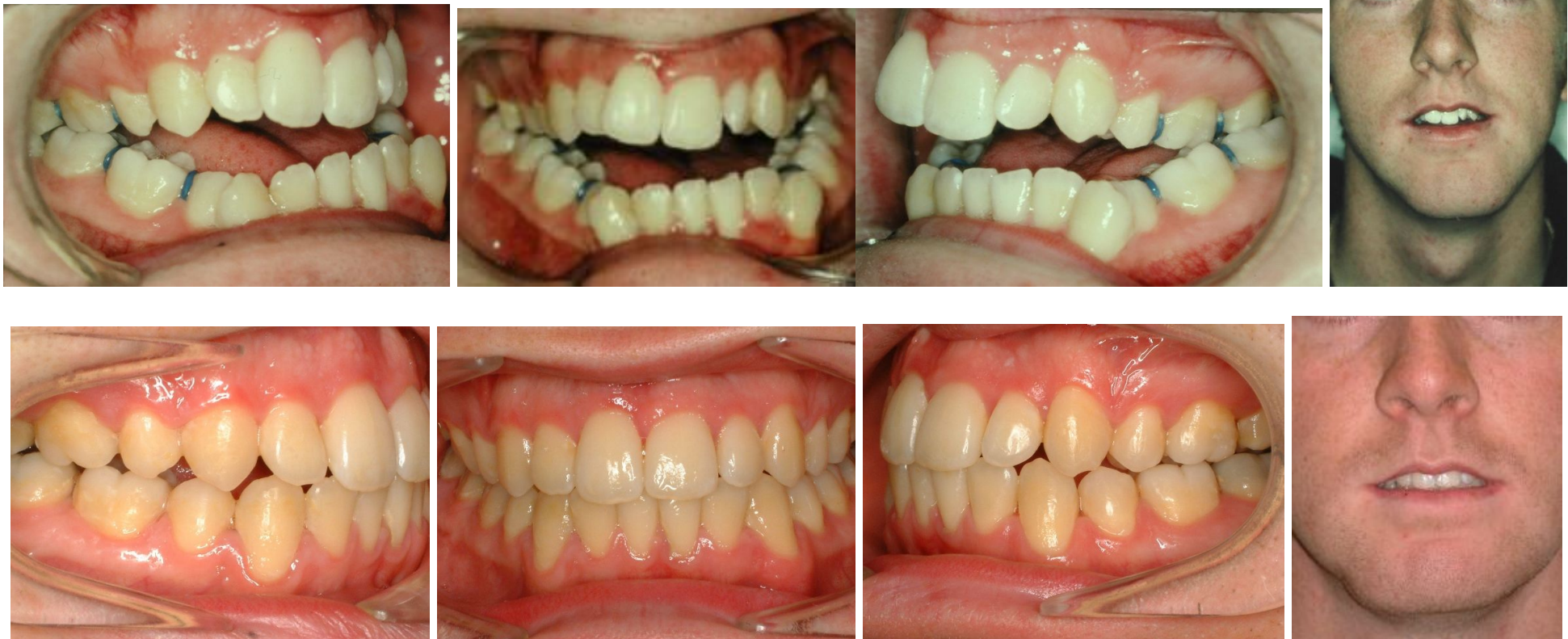

The commercial use of this material is strictly prohibited. Educational use is by permission only © North Sydney Orthodontics 2008