



Dr Charles Daniels
BDS MScD PhD, FDSRCS (Eng)
MOrthRCS(Edin) FDSOrthRCS(Eng)
Specialist Orthodontist

Orthodontic treatment cases

Age : late adolescent . **Problems** : Open bite, crossbite (due to mandibular excess), previously extracted upper first molars. **Treatment**:
Extraction of the lower first molars and fixed appliances to intrude the back teeth. The case took 18 months to complete.



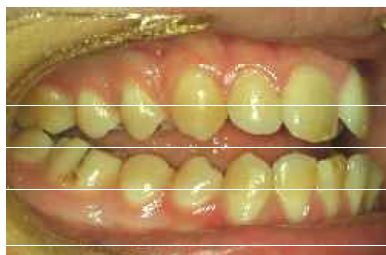

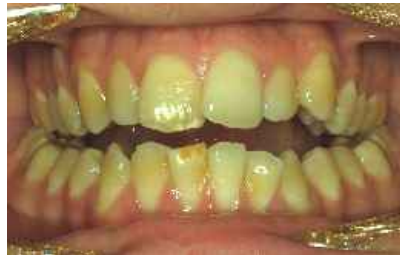

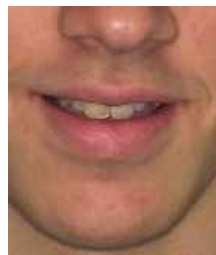

Initial



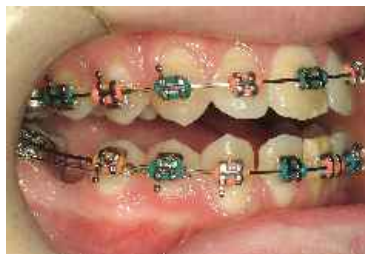

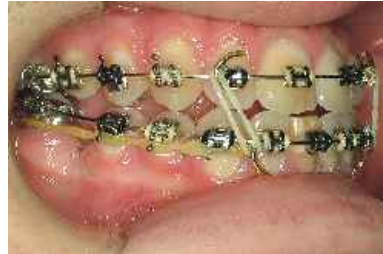

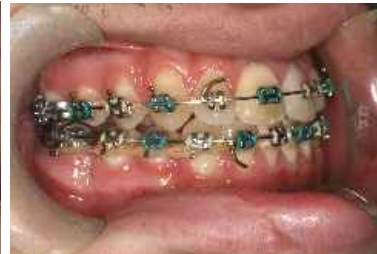

Treatment stages



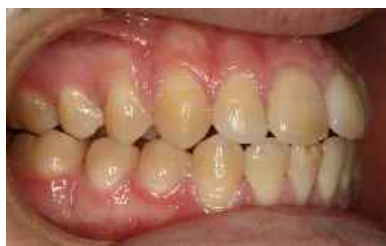

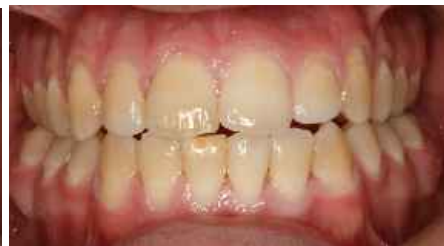

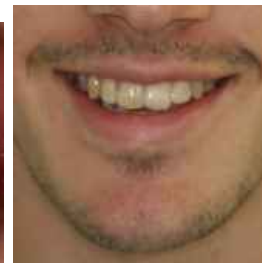

End