



**Dr Charles Daniels**  
BDS MScD PhD, FDSRCS (Eng)  
MOrthRCS(Edin) FDSOrthRCS(Eng)  
**Specialist Orthodontist**

## Orthodontic treatment cases AAA

**Age** adolescent. **Problem** impeded upper canine teeth. **Treatment** : In this case the primary canines are retained and an acceptable appearance may reassure the patient that all is well. However the permanent canine teeth have grown into the palate and are not favourably positioned to spontaneously align. The primary canines were extracted and the permanent canines surgically exposed and aligned using fixed appliances in 20 months.



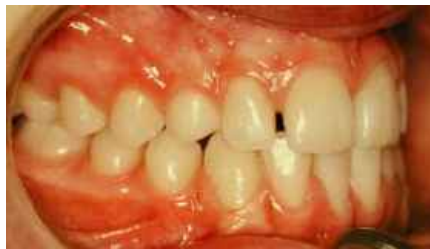

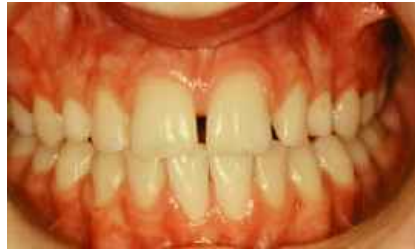

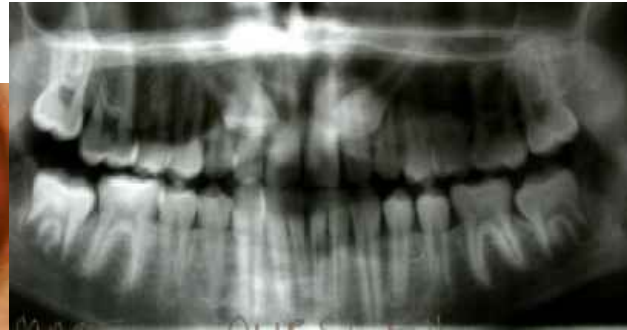

Pre-treatment



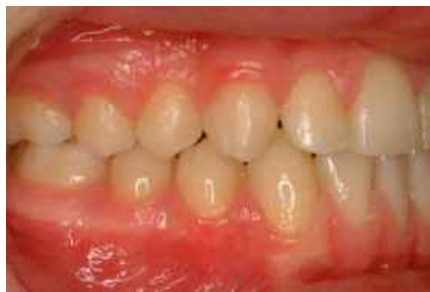

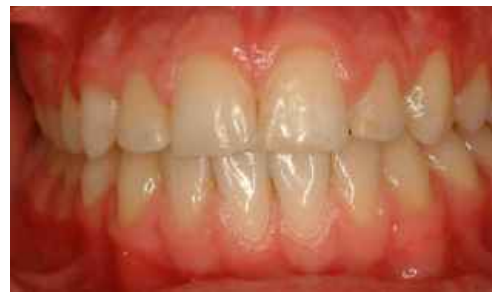

End treatment