

**Age** 9 year old child. **Problem** Incisor crossbite and crowding. **Treatment** : A simple removable appliance using an advancement arch to expand the upper arch. Appliance Treatment took approximately 9 months. The simple appliance has produced an orthopaedic expansion in this young child. Fixed appliances are required to perfect the alignment but the result may already be acceptable tot the patient.



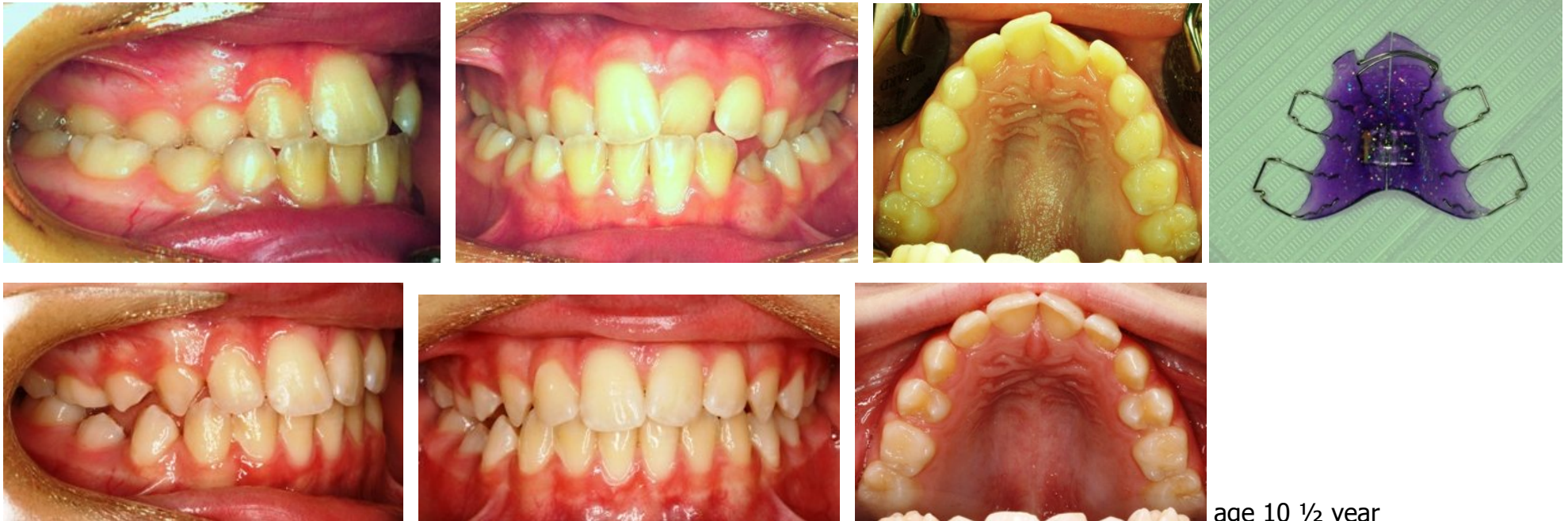

age 10 ½ year