

Dr Charles Daniels
Specialist Orthodontist

Orthodontic treatment cases **North Sydney Orthodontics**

Age young child. **Problem** Incisor crossbite. **Treatment :** A simple fixed appliance and 'cross elastics' and the condition was corrected to a stable result in 8 weeks.



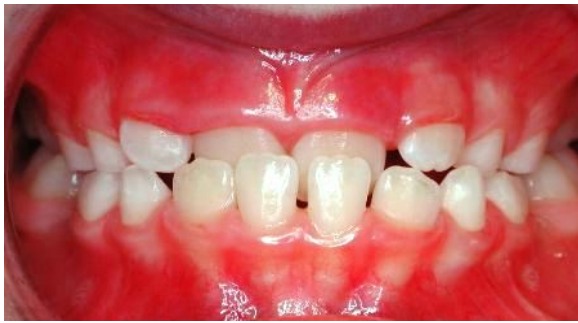

Start



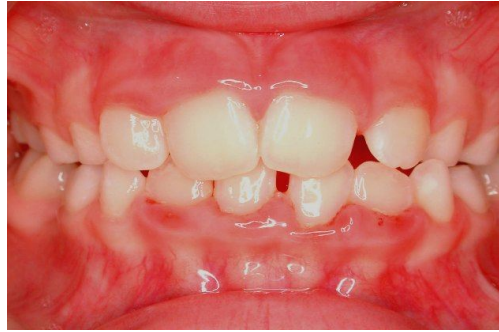

End



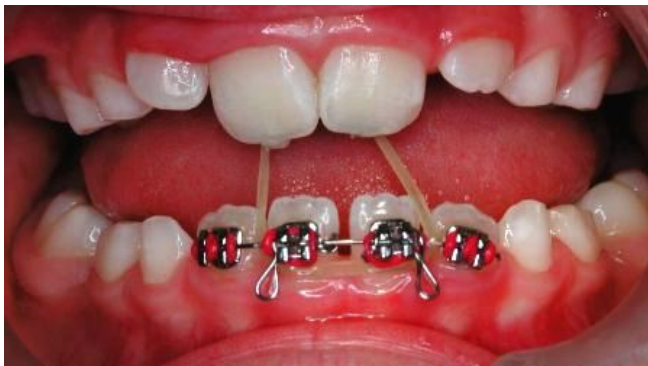

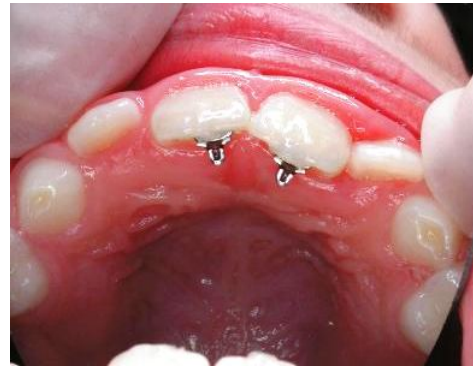

Treatment