



Dr Charles Daniels
BDS MScD PhD, FDSRCS (Eng)
MOrthRCS(Edin) FDSOrthRCS(Eng)
Specialist Orthodontist

Orthodontic treatment cases

Age young child. **Problem** Incisor crossbite. **Treatment** : A simple removable appliance using an advancement arch. Treatment took approximately 3 months



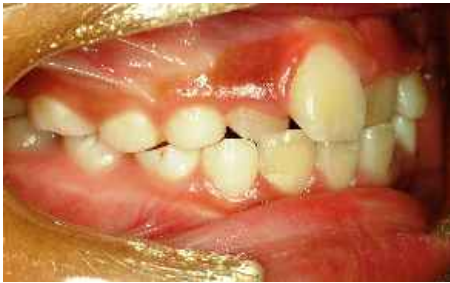

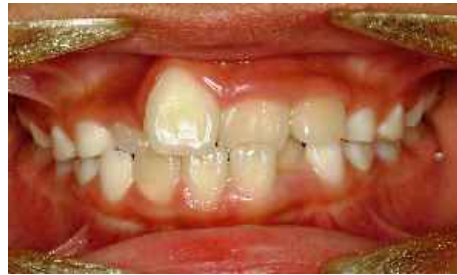

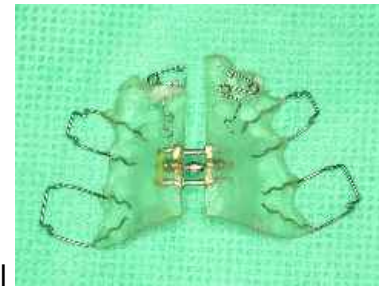

Initial



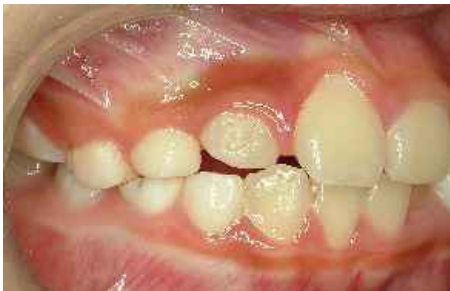

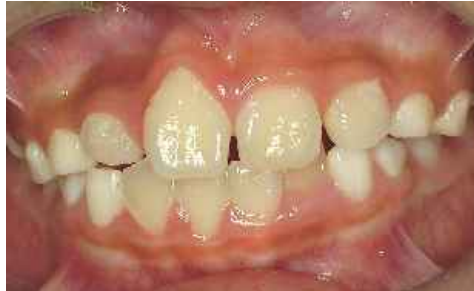

End