

Dr Charles Daniels
Specialist Orthodontist

Orthodontic treatment cases **North Sydney Orthodontics**

Age Adolescent **Problems** Deep Bite, ectopic upper canine, missing upper 2nd premolars, impacted lower 2nd premolars. **Treatment** : Extraction of the remaining second premolar teeth (where present) and surgical exposure and bonding of the impacted canine tooth, fixed appliances in both arches completed treatment in 34 months.



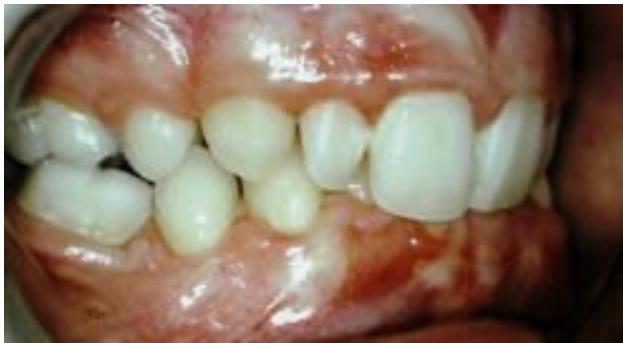

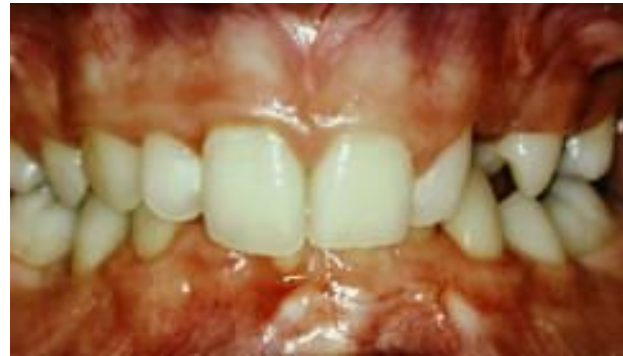

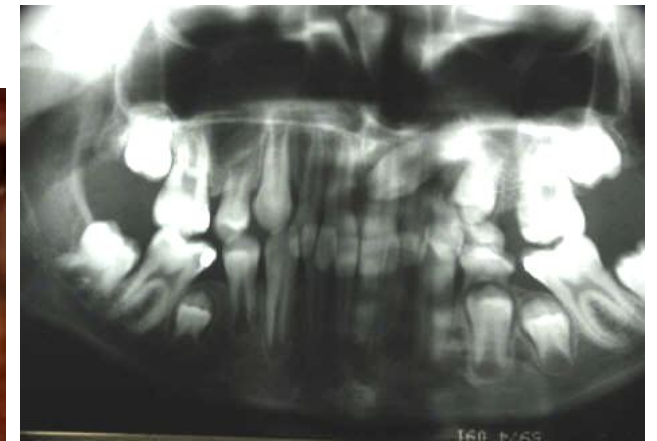

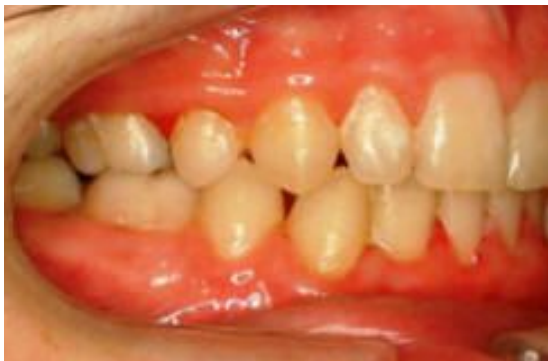

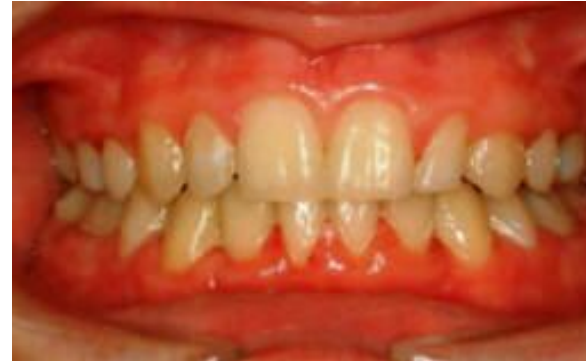

The commercial use of this material is strictly prohibited. Educational use is by permission only © North Sydney Orthodontics 2008