



Dr Charles Daniels
BDS MScD PhD, FDSRCS (Eng)
MOrthRCS(Edin) FDSOrthRCS(Eng)
Specialist Orthodontist

Orthodontic treatment cases SEu

Age adolescent. **Problem** Crowding. **Treatment** : Extract first premolars and fixed appliances to both arches to obtain alignment completed in 18 months.



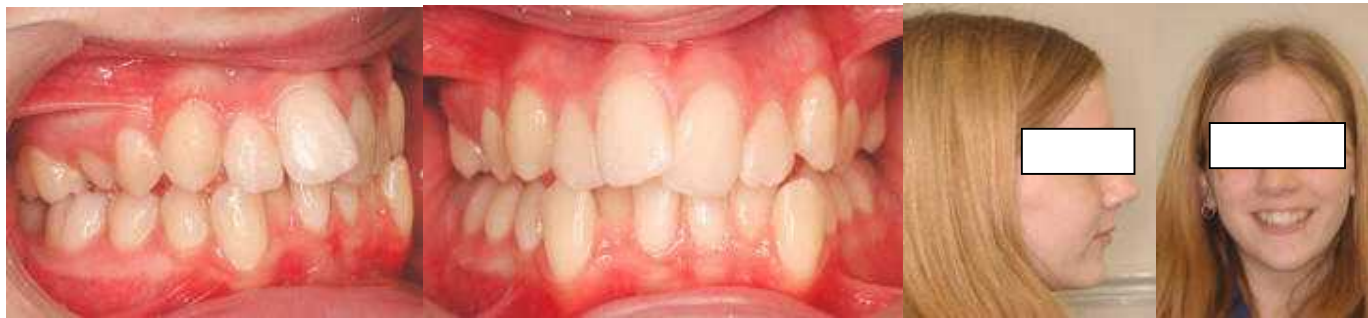

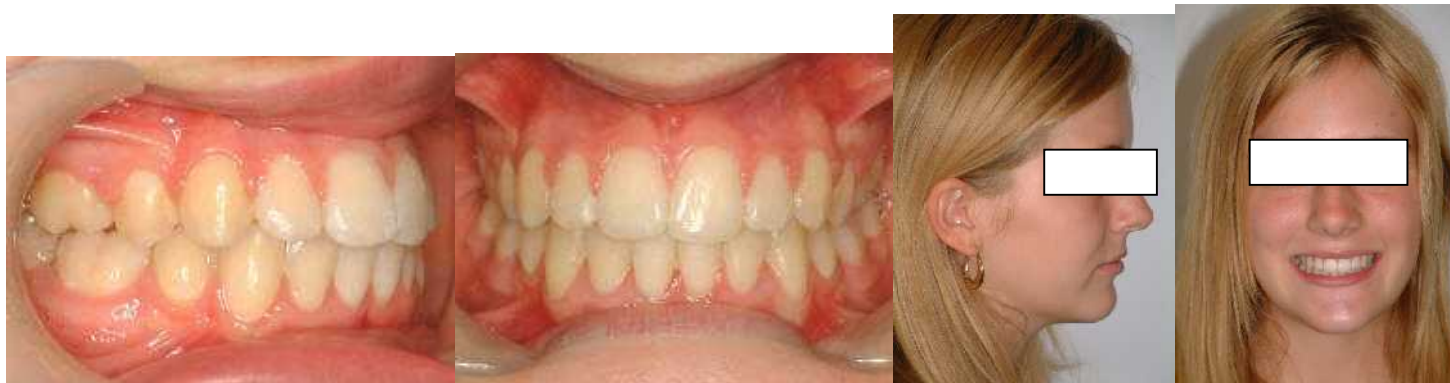

The commercial use of this material is strictly prohibited. Educational use is by permission only © North Sydney Orthodontics 2008