



**Dr Charles Daniels**  
BDS MScD PhD, FDSRCS (Eng)  
MOrthRCS(Edin) FDSOrthRCS(Eng)  
**Specialist Orthodontist**

## Orthodontic treatment cases EHa

**Age** adolescent. **Problem** Mild crowding. **Treatment** : The case was treated with fixed appliances for 20 months.



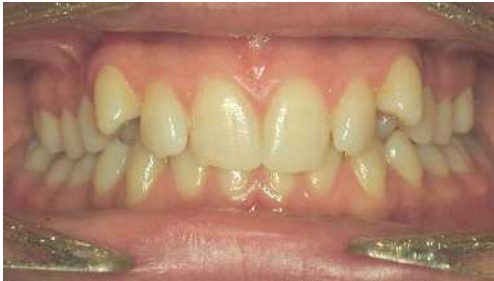

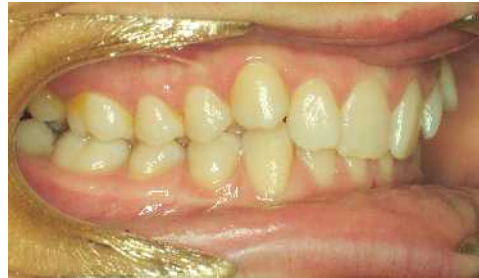

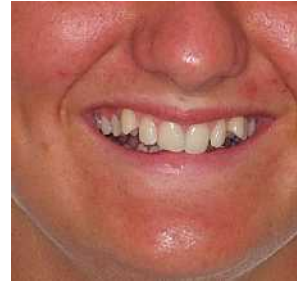

Start



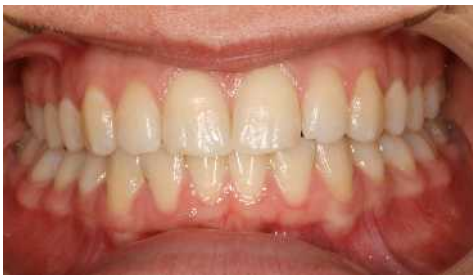

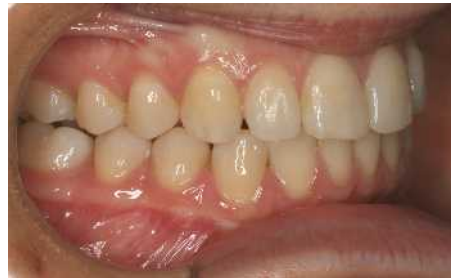

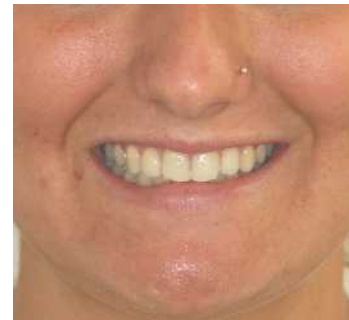

End

The commercial use of this material is strictly prohibited. Educational use is by permission only © North Sydney Orthodontics 2008