



**Dr Charles Daniels**  
BDS MScD PhD, FDSRCS (Eng)  
MOrthRCS(Edin) FDSOrthRCS(Eng)  
**Specialist Orthodontist**

## Orthodontic treatment cases AAA

**Age** adolescent. **Problem** Mild crowding. Lateral open bite. **Treatment** : This mild crowding case required fixed appliances to both arches and completed treatment without extractions in 18 months.



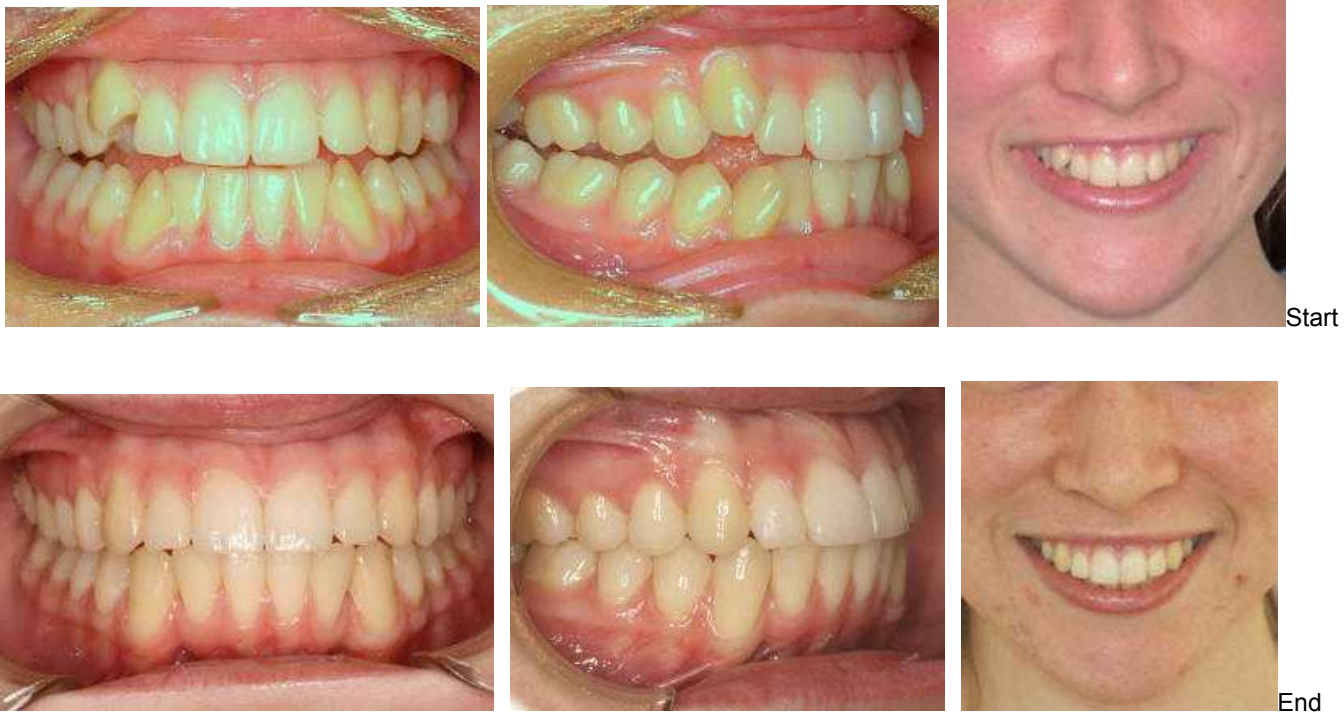

The commercial use of this material is strictly prohibited. Educational use is by permission only © North Sydney Orthodontics 2008