



**Dr Charles Daniels**  
BDS MScD PhD, FDSRCS (Eng)  
MOrthRCS(Edin) FDSOrthRCS(Eng)  
**Specialist Orthodontist**

## Orthodontic treatment cases x105

**Age Adolescent Problems** slightly small lower jaw and moderate crowding. **Treatment** : Fixed appliances to both arches were used to complete treatment without extractions in 26 months.



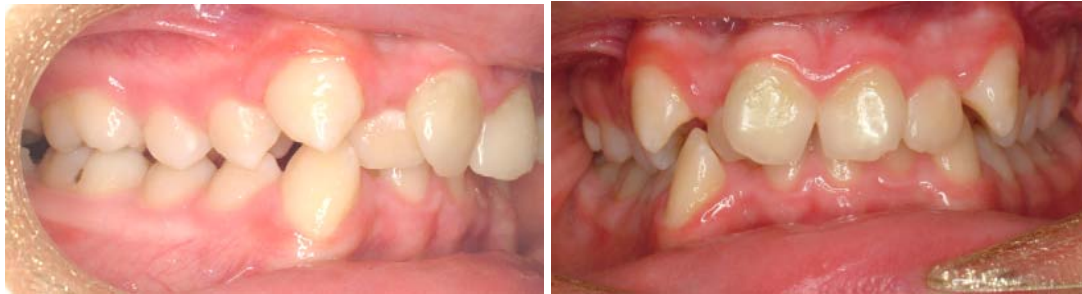

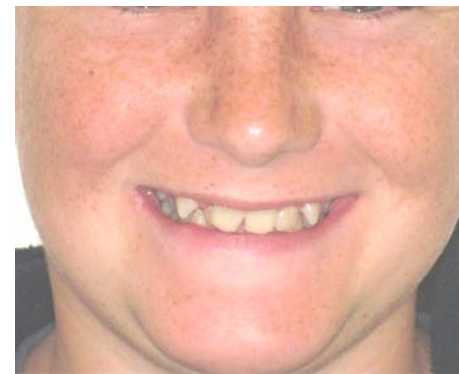

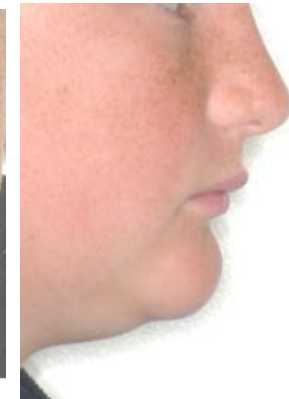

Start



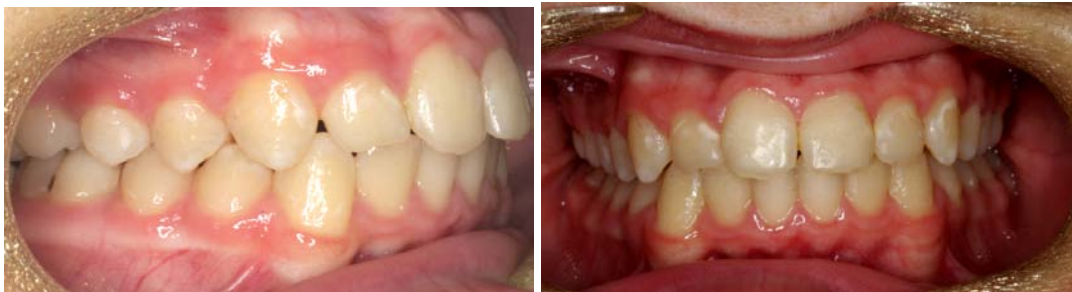

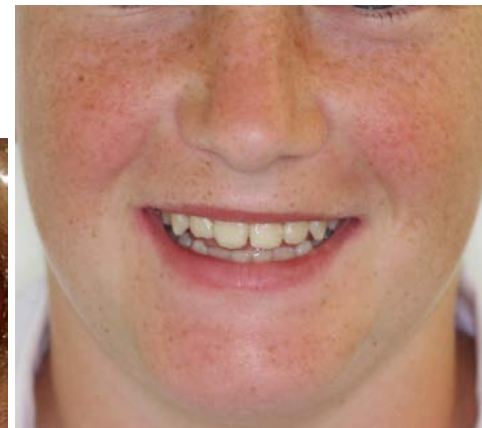

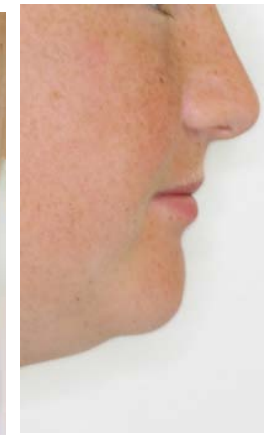

End